

ALLIANCEMED
Nashaat Hamed Ahmed
M
01/01/1976 49 years
FOOT R AP



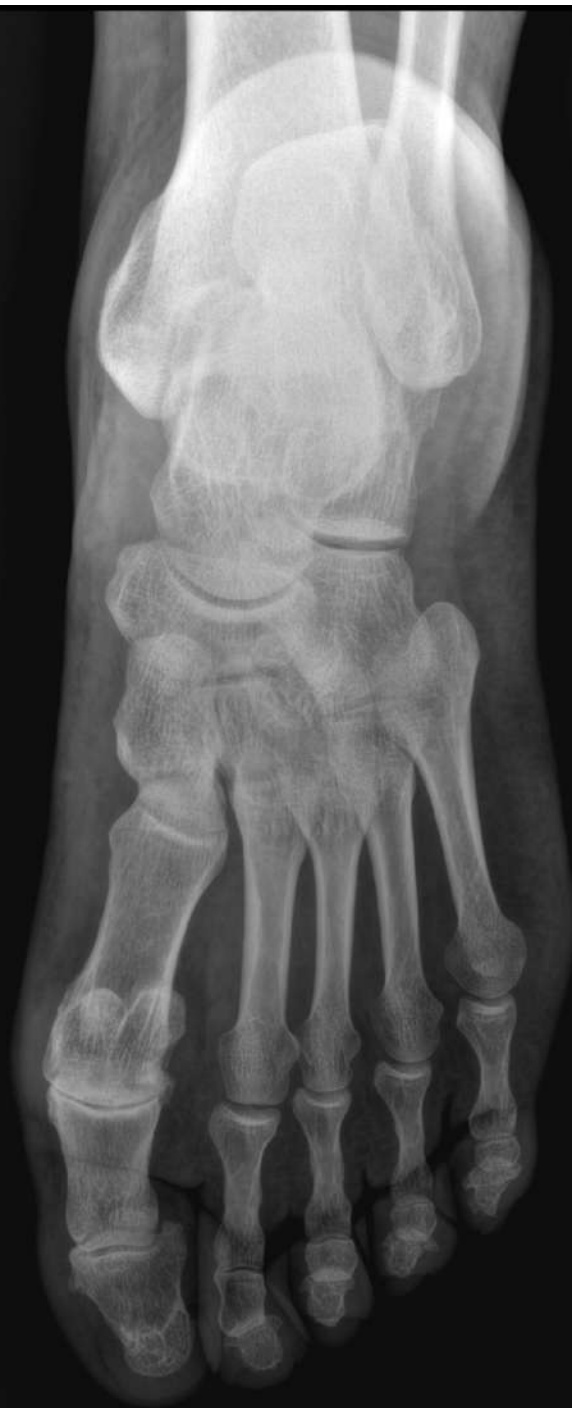

10/08/2025 20:32:38
Advance_Med

Unit: cm
Pixel for Pixel, Mag: 1.00X
W: 55381 L: 24540

ALLIANCEMED
Nashaat Hamed Ahmed
M
01/01/1976 49 years
FOOT R AP

OBLIQUE

An oblique X-ray of the right foot. The image shows the tarsal bones at the base of the foot, including the navicular, trapezoid, and cuboid bones. The five metatarsals are clearly visible, extending from the tarsals to the phalanges of the toes. The phalanges of the five toes are also visible at the bottom of the image. The overall orientation is oblique, providing a different perspective than a standard AP or lateral view.

10/08/2025 20:33:43
Advance_Med

Unit: cm
Pixel for Pixel, Mag: 1.00X
W: 35754 L: 17877